

Dermatofibroma One approach that can be made use of to set apart dermatofibromas from other condition processes is to apply lateral stress to the lesion. A dermatofibroma will certainly show the dimple indicator (also referred to as Fitzpatrick's indication)-- a main depression will certainly show up with side stress. These tiny, flesh-colored sacs under your skin are loaded with keratin-- a soft, cheese-like healthy protein.

Will insurance policy cover dermatofibroma removal?

Insurance policy does not cover mole elimination for aesthetic reasons. Nonetheless, if a medical professional identifies a mole to be dubious for development of skin cancer, insurance coverage will normally cover all or component of the removal cost. GoodRx Friend: Head to toe advantages. One low monthly price.

A dermatofibroma is a typical benign fibrous nodule usually discovered on the skin of the lower legs. Dr. Dupati will have the ability to identify a Dermatofibroma by analyzing the bump. This is a simple procedure where a small piece of skin is eliminated and examined under a microscopic lense to verify the medical diagnosis.

How Doctors Treat Dermatofibroma

No matter what the root cause of a swelling, it is necessary to report any kind of brand-new skin growths, lesions or lumps that hurt, modification color or grow rapidly in dimension to your doctor or skin doctor.

Dermatofibroma-- also referred to as benign coarse histiocytoma-- is a slow-growing, benign skin blemish that normally establishes on the reduced legs. Dermatofibromas occur in adults of every ages but are much more common in females than males. Atrophic variations of dermatofibroma might take place in roughly two percent of situations. They might be considered the 'burnt-out' or terminal phase of the typical coarse histiocytoma. They are generally located on the upper trunk and extremities, in center [Additional reading](#) aged females, and dimpling is classically present.

- Brief hairs obtain "entrapped" in the skin, triggering outbreaks and sometimes infection.
- A skin doctor may take a biopsy to rule out the opportunity of a malignant lesion if bleeding takes place or the blemish does not resemble a normal dermatofibroma.
- One typical instance is a dermatofibroma-- a small, firm bump that usually shows up on the arms or legs.
- [2] Females who cut their legs might be troubled by the razor shocking the sore because region, causing discomfort, blood loss, abrasive changes, and ulcer.
- The lesion is gotten rid of under local anaesthetic, and the wound is gathered stitches.

Ready For Quality On Your Skin Problem?

Intra-lesional steroid injections are one choice, yet it will just reduce the dimension of the bump. Cryotherapy, cryosurgery, lasers, and elimination are all alternatives of therapy, but all of them will certainly leave a scar where the dermatofibroma when was. If you have more than one dermatofibroma on your face, a skin specialist might advise laser surgical procedure. At Fairview Dermatology, we give thorough assessment and therapy for dermatofibromas and various other benign skin developments. These therapy alternatives consist of cryotherapy, shave elimination, and laser therapy. All new skin lesions ought to be reviewed by a skin doctor-- call your physician if you are dealing with the signs and symptoms of dermatofibroma. Nonetheless, sometimes, it may be mistaken for dermatofibrosarcoma protuberans or desmoplastic melanoma. A dermatofibroma generally offers as a singular company papule or nodule on an arm or leg. It is not clear if dermatofibroma is a responsive process or a true neoplasm. The lesions are composed of proliferating fibroblasts.



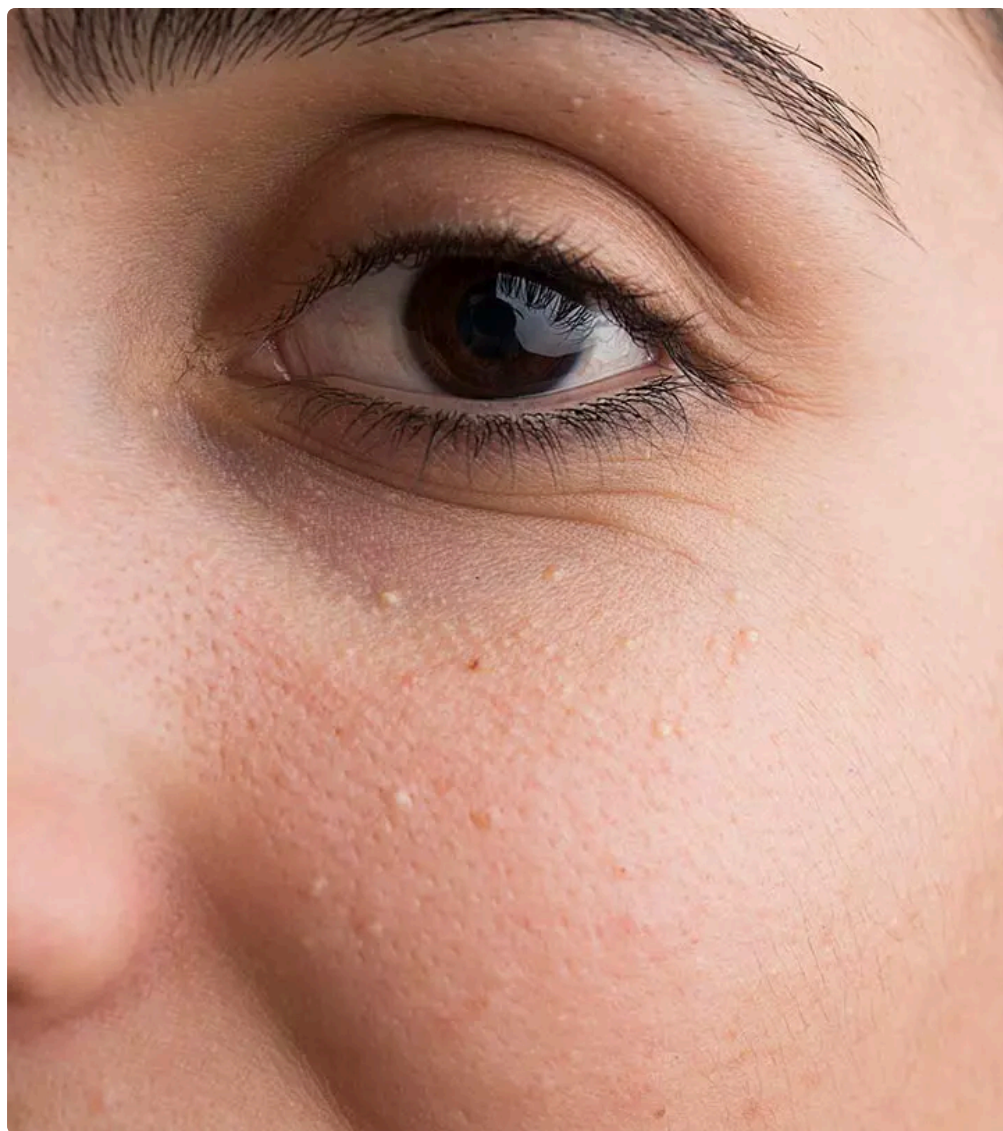

Science Explains 4 Things That Cause Moles And Skin Tags

(And How to Avoid Them)

