SEBORRHEIC KERATOSIS



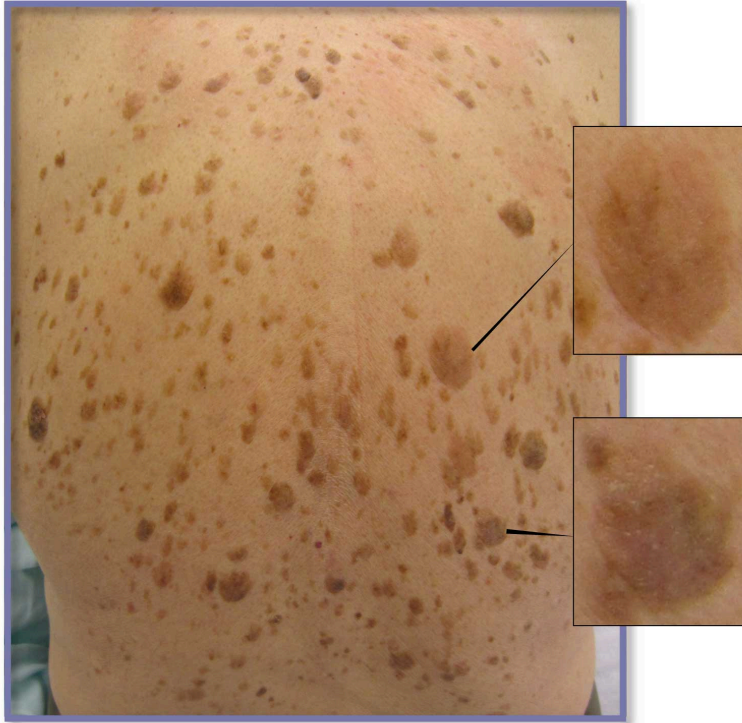

Seborrheic keratoses are benign, beige-brown papules and plaques that have a "stuck-on" appearance.

They can mimic **squamous cell carcinoma (SCC)** but (unlike actinic keratosis) are not a SCC precursor.

Dermatofibroma: Elimination Choices & Creams You could begin seeing them in your 30s and 40s, and get more of them as you age. If one turns dark brownish or black, inform your doctor so they can see to it it's not skin cancer. Most of the times, you will not need treatment for cherry hemangiomas unless they're inflamed or blood loss. If you do not like how they look, talk to your doctor concerning eliminating them. People may explain a difficult mole or unusual scar and are frequently concerned regarding the opportunity of skin cancer cells. Although dermatofibromas are usually asymptomatic, itching and discomfort are commonly noted.

What Not To Do: Home Treatments That Can Make Things Even Worse

- We have just wonderful points to claim concerning Dr. Hudson and his group.
- It additionally talks about dermoscopic findings, conflicts in the literature, and present treatment choices.
- We provide a data source of descriptions from actual physicians on a range of clinical topics.

If the lesion stays and troubles you, medical options are extra trusted than topical items. The trick is verifying the medical diagnosis, especially if the sore is brand-new or altering. Unlike a shallow skin tag or a mole that sits closer to the surface, a dermatofibroma typically includes the dermis, so it can feel secured. That deepness is one reason lotions do not deliver meaningful results.

What autoimmune illness causes dermatofibroma?

Multiple dermatofibromas can be associated with numerous systemic problems including physiologic changes of pregnancy [12], chromosomal abnormalities such as Down syndrome [11], metabolic disruptions such as

DIFFERENCES BETWEEN MOLES, WARTS AND SKIN TAGS



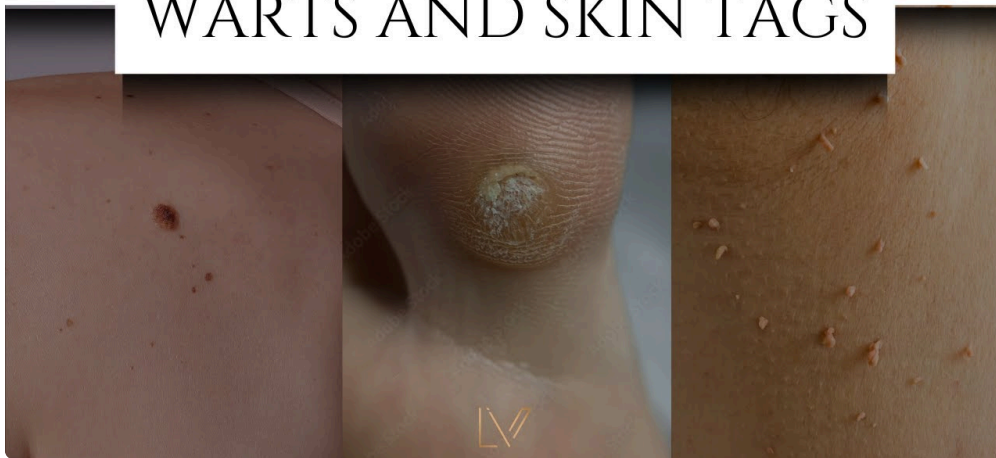

Fairview Dermatology has the most effective skin doctor and team that my other half and I have actually ever before collaborated with. From day one Dr. Hudson has actually constantly made sure to spend top quality time with us, never rushing, answering any kind of and all of our questions, making us really feel very comfortable and well informed at each see. His team is likewise really encouraging, knowledgeable, and recognizing whenever we require assistance. Dr. Hudson enjoys what he does, and it shows the minute he strolls in the space. Getting them inspected ensures you do not overlook the rare ones that aren't. If you all of a sudden establish lots of brand-new dermatofibromas, your medical professional may recommend extra analysis to dismiss underlying causes.

Figure 6

Dermatofibromas have a rubber-like feel to them and are felt under the skin. Like the majority of skin abrasions, they impale or create minor pain if they are touched or bumped. Since they are typically located on the legs, they commonly bleed when they are shaved over. Get in touch with the specialist group at Asheboro Dermatology & Skin Clinic with inquiries or concerns you have regarding dermatofibroma or other skin developments. As a result, you might opt to have the lesion totally excised. However, physicians warn that the permanent mark the surgery leaves behind might look more aesthetically unpleasant than the dermatofibroma.

Dermatofibroma Therapy

If an individual is worried about a bump such as this, a skin specialist needs to be able to diagnose it noticeably. While they are not often hazardous, dermatofibromas can be removed operatively to figure out if it is a malignant bump on the person's body. Generally, just one will certainly show up on the body, while it is possible to have several. The particular tethering of the superior skin to the underlying lesion with lateral compression (pinching), called the dimple indicator, might be a beneficial scientific sign for medical diagnosis. Nevertheless, the presence [Lipo Freeze 2U Cardiff – Advanced Aesthetic Treatments](#) of the dimple sign does not always confirm that the lesion is dermatofibroma, and dermatoscopy may be useful in sustaining the scientific perception. (b) The pin cells penetrate in between surrounding collagen bundles and get into the adventitial collagen around adnexa, form fascicles of storiform, radiating and whorling patterns. Dermatofibromas are usually safe, yet they can be consistent, and they usually sit deeper in the skin than individuals expect. That's why numerous topical items simply don't do what they claim. Dermatofibromas are usually discovered in young to middle age adults, those in their twenties and thirties.